



## Crossroads Veterinary Clinic

2721 Terrell Rd Greenville, Tx 75402

903-454-1563

[www.crossroadsvetclinic.com](http://www.crossroadsvetclinic.com)



Canine Dental Record: "Jessie Jane" – 4 yr F/S Heeler

### **BEFORE DENTAL:**



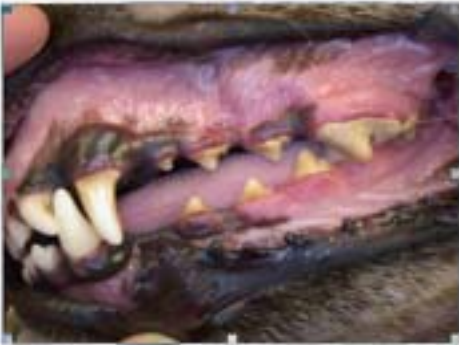

### **AFTER DENTAL:**



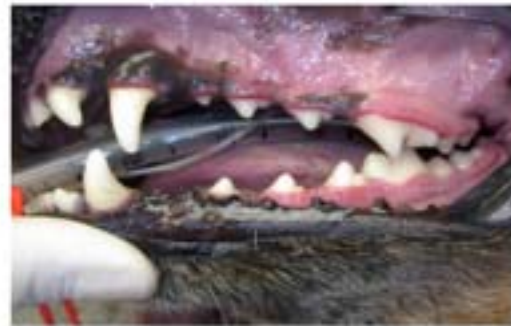

#### **GINGIVITIS:**

GRADE 1 – MILD

#### **EXTRACTIONS:**

NONE

#### **OTHER FINDINGS/PROCEDURES:**

NONE

#### **FOLLOW-UP:**

NONE

#### **HOME CARE INSTRUCTIONS:**

FINISH ALL ANTIBIOTIC

FEED SOFT FOOD FOR 1 WEEK, BRUSH TEETH AND USE ORAL GEL/RINSE

RESTRICT ACTIVITY FOR 1-2 DAYS

CALL WITH ANY QUESTIONS OR CONCERNS